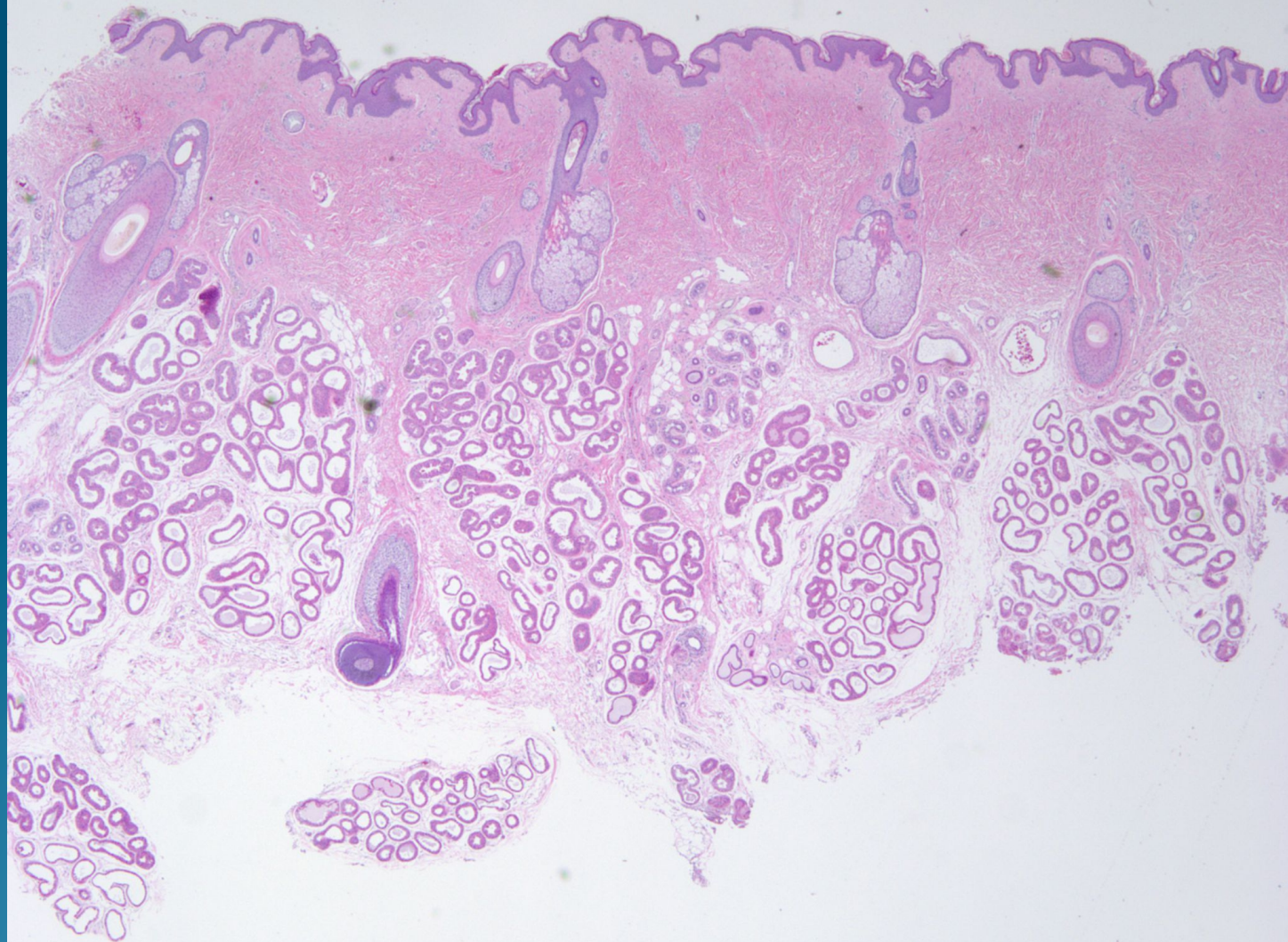
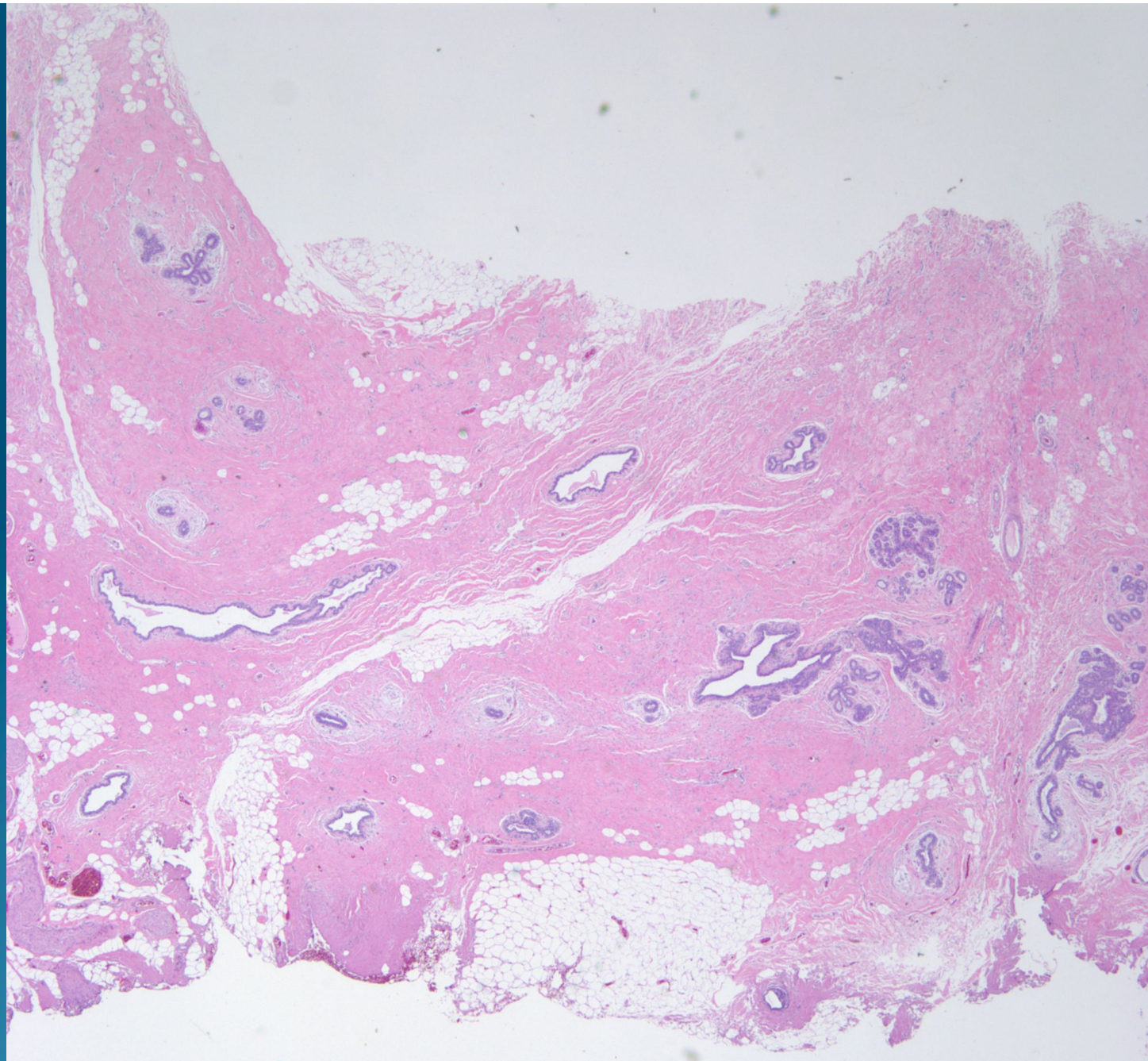
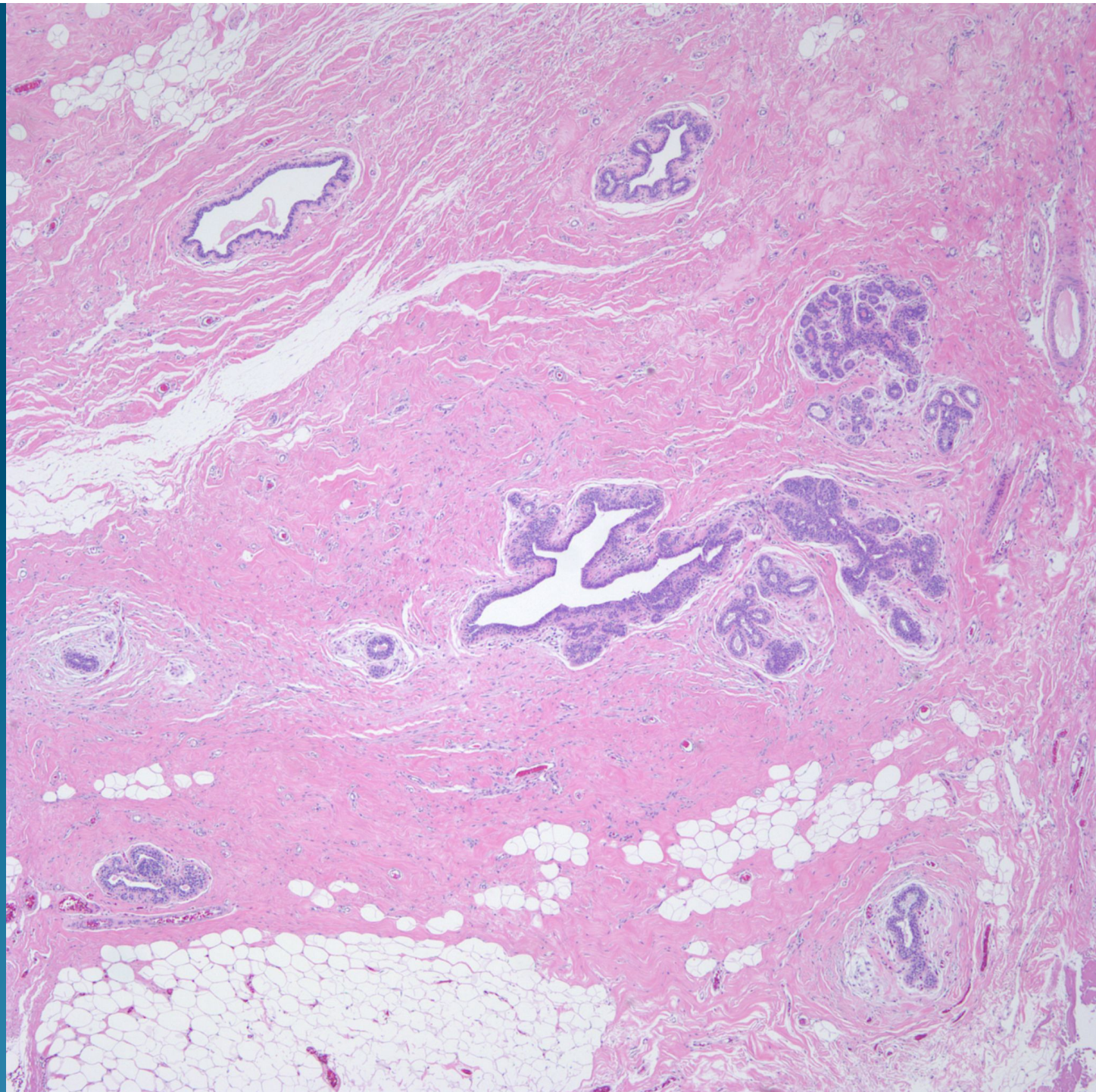
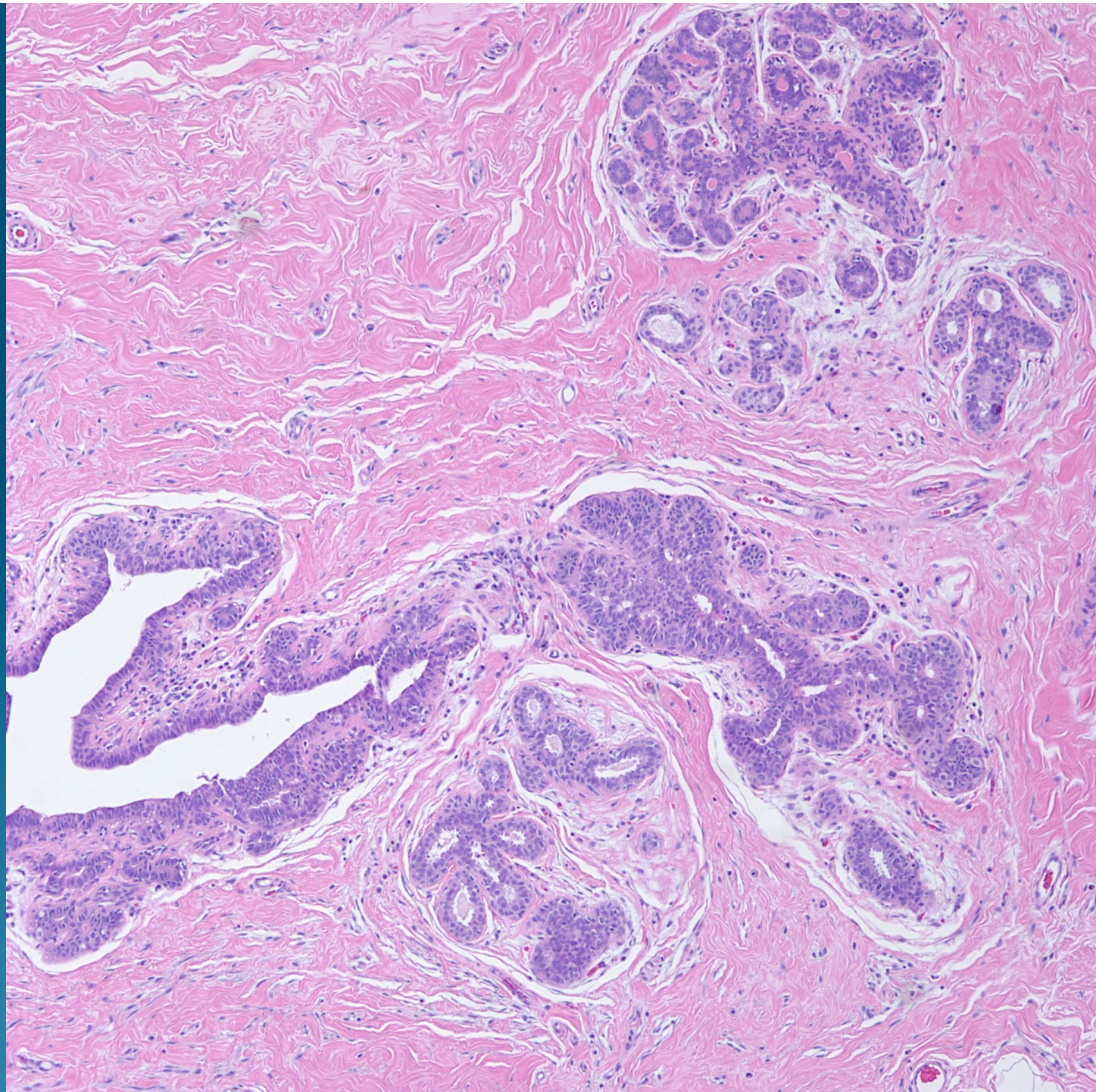
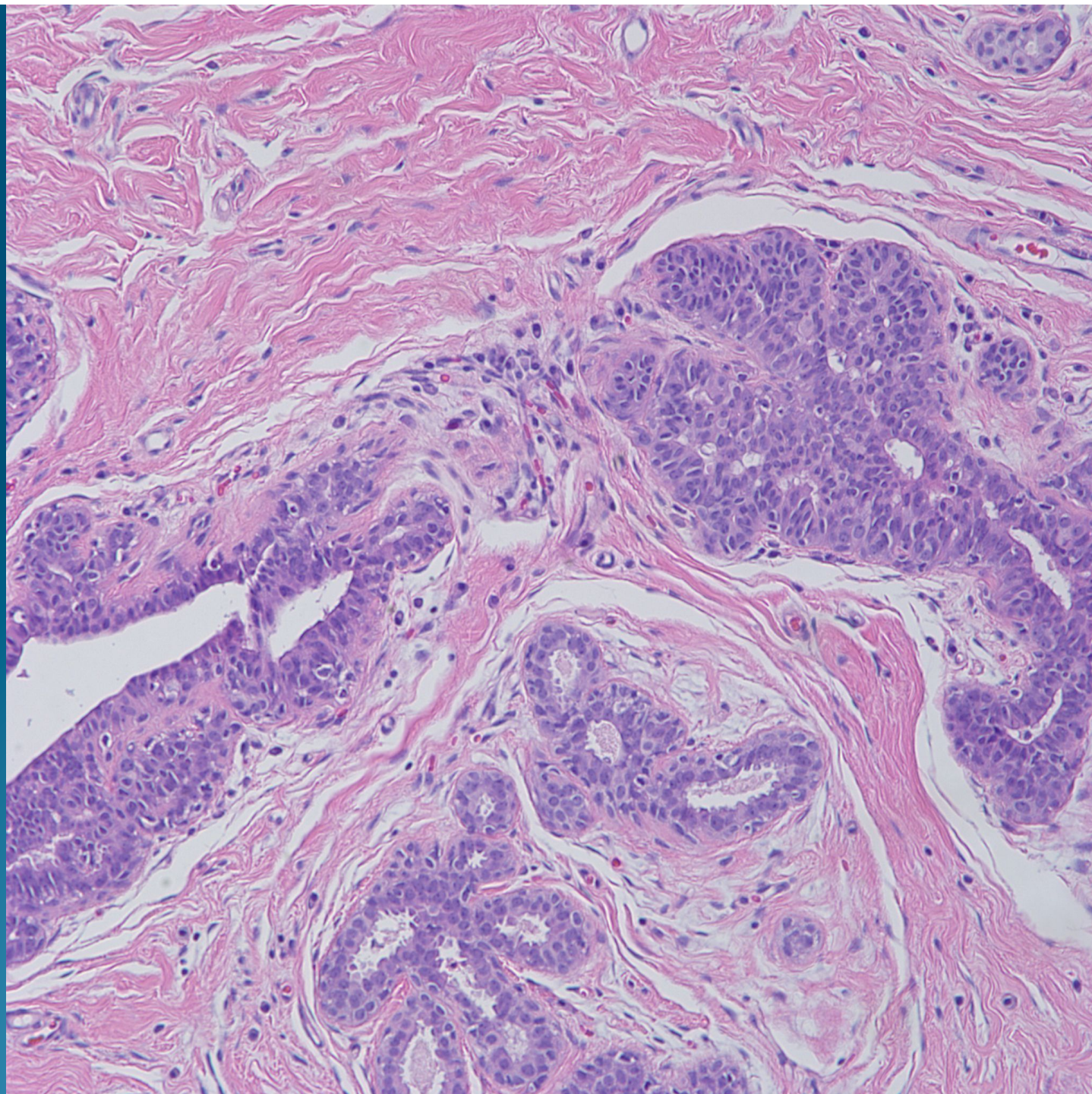












Accessory Breast Tissue

Clinically, usually in the “milk line”

Breast
Lobules
And
ducts

Pauci-
cellular
stroma

